International Journal of Medicine and Pharmacy
December 2018, Vol. 6, No. 2, pp. 15-20
ISSN 2372-5087 (Print) 2372-5095 (Online)
Copyright © The Author(s). All Rights Reserved.
Published by American Research Institute for Policy Development
DOI: 10.15640/ijmp.v6n2a3
URL: https://doi.org/10.15640/ijmp.v6n2a3

Banana Peel Extract as Adjuvant Therapy for Periodontitis: Histometrical and Morphometrical Analysis in *Rattus norvegicus*

Suryono¹, Vincensia Maria Karina¹, Osa Amila Hafiyyah¹ Delia Nigrahaning Rasti², Citra Ayu Widowati², Ainul Khusna²

Abstract

Purpose: To examine the effectivity of Banana (*Musa paradisiaca L.*) peel extract gel as adjuvant therapy for periodontitis. **Sample**: this experiment used 57 rats which divided into three groups; positive control group (received hyaluronic acid gel), treatment group (received banana peel extract) and negative control group (received base gel without active ingredient). **Method:** Aggregatibacteractinomycetemcommitanssus pension was injected on palatal surface of upper second molar of rats to induce periodontitis. The rats then treated with hyaluronic acid gel, banana peel extract gel and base gel based on its group on upper molar teeth twice a day. Histological evaluation was performed to evaluate treatment effectivity after 3, 5, 7, 14, and 28 days using Haematoxylin Eosin and Mallory Trichrome staining. **Result**: 10% banana peel extract increased angiogenesis, alveolar bone height and collagen density. Angiogenesis on treatment group was statistically different (p<0,05) from other groups, with means value of angiogenesis 10,89. Alveolar bone height measurement using morphometric method showed 379μm whereas histometric alveolar bone height showed 163,5μm. Collagen density also observed higher with the other group (51,24%). **Conclusion:** Banana (*Musa paradisiaca L.*) peel extract gel can be used as adjuvant therapy candidate for periodontitis.

Introduction

Periodontitis is inflammation located on periodontal tissue. Periodontitis occurs because of the interaction between the periodontal tissue and bacteria^{1, 2}. The most bacteria for periodontal diseases are *Porphyromonasgingivalis* and *Aggregatibacteractinomycetemcommitans*, which produce toxin called lipopolysaccharide. Periodontal tissue destruction induced by lipopolysaccharide and activated the inflammatory cytokine such as IL-1, IL-6 and TNF- α^3 . Periodontal tissue destruction on periodontitis is the major cause of tooth loss on adult, this can be a problem because tooth loss may have bad implication on oral health-related quality of life⁴. The initial treatment performed for periodontitis are scaling and root planning, which followed by adjuvant or additional therapy such as local application of hyaluronic acid gel. Adjuvant therapy support and promote healing process which by its action as antinflammation, antibacterial and inducing cell growth.⁵. Periodontal tissue healing occurs when nearby stem cells migrate to the destructed tissue and differentiate into new specific cells and replace the destructed cells⁶.

Challenge in adjuvant the raphy availability

The obstacles in hyaluronic acid gel as adjuvant therapy for periodontitis is the unavailability in some country and high in price, thus make some scientist looking for new local natural resources which available with lower price⁷.

¹ Periodontics Department, Faculty of Dentistry, Universitas Gadjah Mada

² Clinical Study Program Student, of Faculty of Dentistry, Universitas Gadjah Mada

Banana (Musa paradisiaca L.) peel waste

Banana (*Musa paradisiaca L.*) peel wastes usually either proceed into livestock feed or just thrown away. Banana peel waste is proposed as new local resource to substitute the hyaluronic acid gel as adjuvant therapy for periodontitis because banana peel extract contain active substances such as gallic acid, gallocatechin, flavonoid and saponin, thus make banana peel have beneficial properties such as antiinflammation, antibacterial and inducing cells growth^{8, 9}.

Material and Method

Materials

10% banana peel extract gel was obtained by maceration method then extracted using 96% ethanol. Sodium Carboxymethyl Cellulose (CMC-Na) was used as gelation agent, propyl paraben and aquadest added until reached the concentration of 10%. Hyaluronic acid gel was obtained from the Gengigel® which contain 0,2% hyaluronic acid. CMC-Na gel was obtained by mixing CMC-Na powder with aquadest until it reach the concentration 2%.

Experimental Design

Gingiva of maxillary molar was injected by 10° cfu/ml *A. actinomycetemcomitans* suspension in phosphat buffer saline once a day for five days to induce periodontitis. Fifty-seven of male *Rattus norvegicus* were divided in three groups. CMC-Na gel was given for the first group as negative control. Banana peel extract gel was applied for the second group, and 0,2% hyaluronic acid gel was applied for third group as positive control. Gel was applied topically on maxillary molar twice a day.

The rats were sacrificed on day 3, 5, 7, 14, 28Samples in the form of periodontal tissue was carried out on 3rd, 5th, 7th, 14th, and 28th in each group. Angiogenesis and collagen density were observe histologically using binocular microscope and Optilab® in 400x magnification. Alveolar crest height was observed histologically and morphometrically.

Data of angiogenesis, alveolar bone height and collagen density were taken from histopathologic counting and measuring under light microscope and Optilab®. To get angiogenesis data, we counted alveolar bone's blood vessel in haematoxillin eosin-dyed slide with Image Raster® software. Alveolar bone height were measured by drawing out a line from cemento enamel junction of first and second molar to apical with Image Raster® software. Besides, alveolar bone height were also measured morphometrically using Digimizer®software. The density of periodontal ligament's collagen was measured on Mallory trichrome dye with Image J programme.

The significance level establised for all analyses was 5%. To see influence of those three gels to angiogenesis, alveolar bone height, and collagen density, we performed Two Way Anova analysis and continued by Post Hoc Test with Least Significant Difference (LSD) method.

Results

The results of the study showed application of 10% banana peel extract gel increased angiogenesis, alveolar bone height in histometric and morphmetric method and collagen density.

Suryono et al. 17

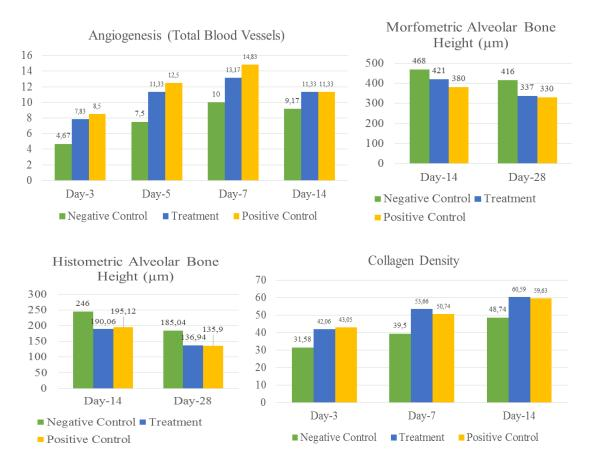

Picture 1. Diagrams showed means of angiogenesis (A), morphometric alveolar bone height (B), histometric alveolar bone height (C) and collagen density (D).

Angiogenesis

Picture 1(A) showed amount of blood vessels in all groups increased from day 3 to 7 and decreased at day 14. The amount of blood vessels in rats given CMC-Na on day 3, 5, 7 and 14 were 4,67; 7,5; 10 and 9,17; while in rats given 10% banana peel extract were 7,83; 11,33; 13,17 and 11,33. Rats which given hyaluronat acid gel showed highest amount of blood vessels on day 3, 5, 7 and 14 (8,5; 12,5; 14,33 and 11,33).

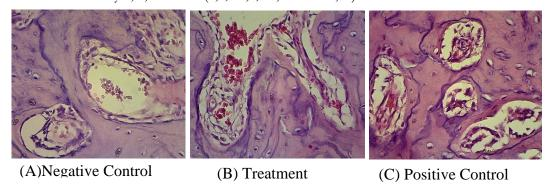

Two Ways Anova indicates significance difference (p<0,05) of total blood vessels between three groups, which mean the three gels can influenced total blood vessels. Altough in positive control groups showed highest amount of blood vessels in all day, based on LSD test, there is no significance different (p>0,05) between treatment and positive control groups.

Alveolar Bone Height

According to morphometric and histometric method, in all groups from day 14 to 28 showed reduction of the distance between CEJ and alveolar bone crest (picture 1 (B and C)). It means the healing process was conducted and the alveolar bone crest got higher. The longest distance was owned by negative control group (morphometric: day 14 (468 μ m) and day 28 (416 μ m); histometric day 14(246 μ m) and day 28 (185,04 μ m)) while the shortest by positive control group (morphometric: day 14 was 380 μ m and 28 was 330 μ m; histometric day 14 (195,12 μ m) and day 28(135,9 μ m)). However, the distance between positive control and treatment (morphometric: day 14 (421 μ m) and day 28 (337 μ m); histometric day 14(190,06 μ m) and day 28 (136,94 μ m) almost equal. The two way anova analysis showed significance difference (p<0,05) between three groups and LSD test showing no significance different (p>0,05) between treatment and positive control groups.

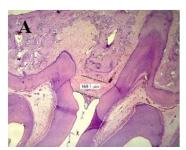

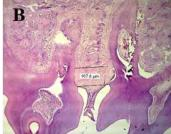

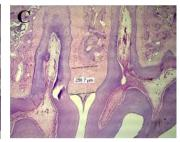

Picture 2. Positive control group (A), treatment group (B), negative control group (C)

Collagen Density

Based on picture 1(D), the density of periodontal ligament's collagen increased day by day. on day 7 and 14, application of 10% banana peel extract gel showed the most dense collagen (53,66% and 60,59%) rather than negative group (39,5% and 48,74%) and positive group (50,74% and 59,63%). Two Way Anova analysis indicates significance difference (p<0,05) of collagen density between three groups and LSD test showing no significance different (p>0,05) between treatment and positive control groups.

Discussion

Experimental results showed significant different between negative control group and positive control group either the treatment group. Topical aplication of hyaluronic acid gel (Gengigel®) and 10% banana peel extract gel could improve angiogenesis, collagen density, and alveolar bone height in periodontitis healing. These were caused by variable content among those gel. Bioactive components of yaluronic acid gel and banana peel extract gel have terapeutic effect that could promote periodontal tissue healing, while 2% CMC-Na gel does not have bioactive components that could promote periodontal tissue healing.



Negative control group

Treatment group

Positive control group

The amount of blood vessel on control positive and treatment group showed unsignificant difference. According to that data, it could be told that banana peel extract gel could induce blood vessel proliferation as well as hyaluronic acid gel. Tannin in banana peel extract could promote VEGF expression that later could promote endotelproliferation¹⁰. Hyaluronic acid contains low weight molecular hyaluronic acid that could induce endotel proliferation as tanin in banana peel extract¹¹.

Suryono et al. 19

Flavonoid in banana peel extract could inhibit matrix metalloproteinase activity by bonding metal component of MMP^{12, 13}.Flavonoid was also could promote ILGF-1, PDGF, and TGF-β1 expression were later could promote fibroblast proliferation and collagen synthesis^{10, 14}. Gallocathecin in banana peel extract could increase tissue hidroxyproline¹⁵. Hidroxyproline was one of collagen matrix component¹⁶. Hyaluronic acid gel also could promote fibroblast proliferation and inhibit MMP ekspresion as well as banana peel extract gel, so that both of them could increase collagen density in periodontitis healing¹⁷.

Banana peel extract contain galat acid and gallocathecin that could inhibit oxidative stress reaction ¹⁵. Inhibition of oxidative stress reaction could inhibit osteoclastogenesis by decreasing RANK expression and increasing osteoprotegrin production. Osteoprotegrin could bind RANK so that osteoprotegrin-RANK binding could prevent RANK and RANKL binding and prevent activation of osteoclast precursor become osteoclast¹⁸. Flavonoid of banana peel extract as antiinflammation could inhibit IL-1, IL-8, and TNF-α activity. Hyaluronic acid gel also has antioxidant and antiiflammation effect as well as banana peels extract¹¹. The difference between hyaluronic acid gel and banana peel extract gel are banana peel extract contain saponin that could induce bone morphogenetic protein expression. Increasing of BMP expression could inhibit osteoclast formation and induce osteoblast proliferation so that bone matrix production could increased¹⁹.

Summary

Banana (*Musa paradisiaca* L.) peel extract significantly improve periodontal healing by increasing alveolar bone height, collagen density on periodontal ligament and angiogenesis of alveolar bone, thus can be concluded that banana (*Musa paradisiaca* L.) peel extract gel can be used as adjuvant therapy candidate for periodontitis.

References

- Han, X., Lin, X., Yu, X., Lin, J., Kawai, T., LaRosa, K., & Taubman, M., Porphyromonas gingivalis Infection-Associated Periodontal Bone Resorption is Dependent on Receptor Activator of NF-κB Ligand, Infect. Immun. 2013; 81(5): 1502–1509.
- Malik, R., Changela, R., Krishan, P., Gugnani, S., & Bali, D., Virulence factors of Aggregatibacter actinomycetemcomitans: A status update, *J. Int. Clin. Dent. Res. Organ.* 2015; 7(2): 137–145.
- Tomofuji, T., Irie, K., Sanbe, T., Azuma, T., & Morita, M., Periodontitis and Increase in Circulating Oxidative Stress, *Ipn. Denr. Sci. Res.* 2009; 45(1): 46–51.
- Gerritsen, A. E., Allen, P. F., Witter, D. J., Bronkhorst, E. M., & Creugers, N. H. Tooth loss and oral health-related quality of life: a systematic review and meta-analysis. *Health and Quality of Life Outcomes*. 2010; 8:126.
- Smiley, C.J., Tracy, S.I., Abt, E., Michalowicz, B. S., & Estrich, C., Evidence-based clinical practice guideline on the nonsurgical treatment of chronic periodontitis by means of scaling and root planing with or without adjuncts, *The Journal of the American Dental Association*. 2015; 146(7): 525–535
- Pejcic, A., Kojovic, D., Mirkovic, D., & Minie, I., Stem Cell for Periodontal Regeneration, *Balkan J. Med. Gen.* 2013; 1(16): 7–12.
- Habiboallah, G., Mahdi, Z., Nasroallah, S., & Massoud, Z., Enhancement of Periodontal Healing by Application of a Novel Ointment Compared with Hyaluronic Acid, Histological Observation in Animal Model, *Mod. Res. Inflamm.* 2014; 3:71–81.
- Rajender, A., Andhare, M., & Musa, K., Banana Peel (Musa paradisiaca): Can It be a Revolunationary Change in Periodontal Therapy?: A Review, *Int. J. Sci. Res.* 2016; 5(7): 357–359.
- Sawen, D., & Sraun, T., The Waste Potency of Banana Skin (Musa paradisiaca L.) from Junkfood Salesman in Manokwari City, Seminar Nasional Teknologi Peternakan dan Veteriner, 2011; 558–563.
- Sabirin, I. P. R., Maskoen, A. M., Hernowo, B. S., 2013, Peran Ekstrak Etanol Topikal Daun Mengkudu (Morinda citrifolia L.) pada Penyembuhan Luka Ditinjau dari Imunoekspresi CD34 dan Kolagen pada Tikus Galur Wistar, MKB, 45(4): 226–233.
- Litwiniuk, M., Krejner, N., Gizela, T., 2016, Hyaluronic Acid in Inflammation and Tissue Regeneration, *Wounds*, 28(3): 78-88.
- Stepcevic, T., Piljac, J., Berghe, D. Vanden., 2006, Effect of Different Flavonoids on Collagen Synthesis in Human Fibroblasts. *Plant Foods for Human Nutrition*, 61(1): 29–34.

- Nield-Gehrig, J. S., Willmann, D. E., 2011, Foundations of Periodontics for the Dental Hygienist, Lippincot William and Wilkins, Philadelphia.
- Budi, H. S., Kriswandini, I. L., Sudjarwo, S. A., 2016, Ambonese Banana Stem Sap (Musa paradisiaca var. sapientum) Effect on PDGF-BB Expressions and Fibroblast Proliferation in Socket Wound Healing, *International Journal of ChemTech Research*, 9(12): 558-564
- Pereira, A., Maraschin, M., 2015, Banana (Musa spp) from peel to pulp: Ethnopharmacology, source of bioactive compounds and its relevance for human health. *Journal of Ethnopharmacology*, 160: 149–163.
- Hamidpour, R., Hamidpour, Sohiela Hamidpour, M., Shahlari, M., Sohraby, M., & Shahlari, Nooshin Hamidpour, R., 2017, Russian olive (Elaeagnus angustifolia L.): From a variety of traditional medicinal applications to its novel roles as active antioxidant, anti-inflammatory, anti-mutagenic and analgesic agent, *Journal of Traditional and Contemporary Medicine*, 7(1): 24–29.
- Rajan, P., Bramappa, R., Rao, N. M., Pavalur, A. K., 2014, Hyaluronic Acid As an Adjunct to Scaling and Root Planning in Chronic Periodontitis, A Randomized Clinical Trial, *Journal of Clinical and Diagnostic Research*, 8(12): 11-14.
- Boyce, B. F., Xing, L., 2007, Biology of RANK, RANKL, and Osteoprotegrin, Arthritis Res Ther, vol(9)...
- Niu, Y. B., Kong, H., Li, Y. H., Fan, L., Pan, Y., Li, C., 2015, Radix Dipsaci Total Saponin Stimulate MC3T3-E1 Cell Differentiation Via the Bone Morphogenetic Protein-2/MAPK/Smad-dependent Runx2 Pathway, Molecular Medicine Report, 11(6),v pp.4468-4472.